

FIG. 1

FIRST CASE: MANAGEMENT OF LOSS OF ATRIAL CAPTURE OR OF AVB

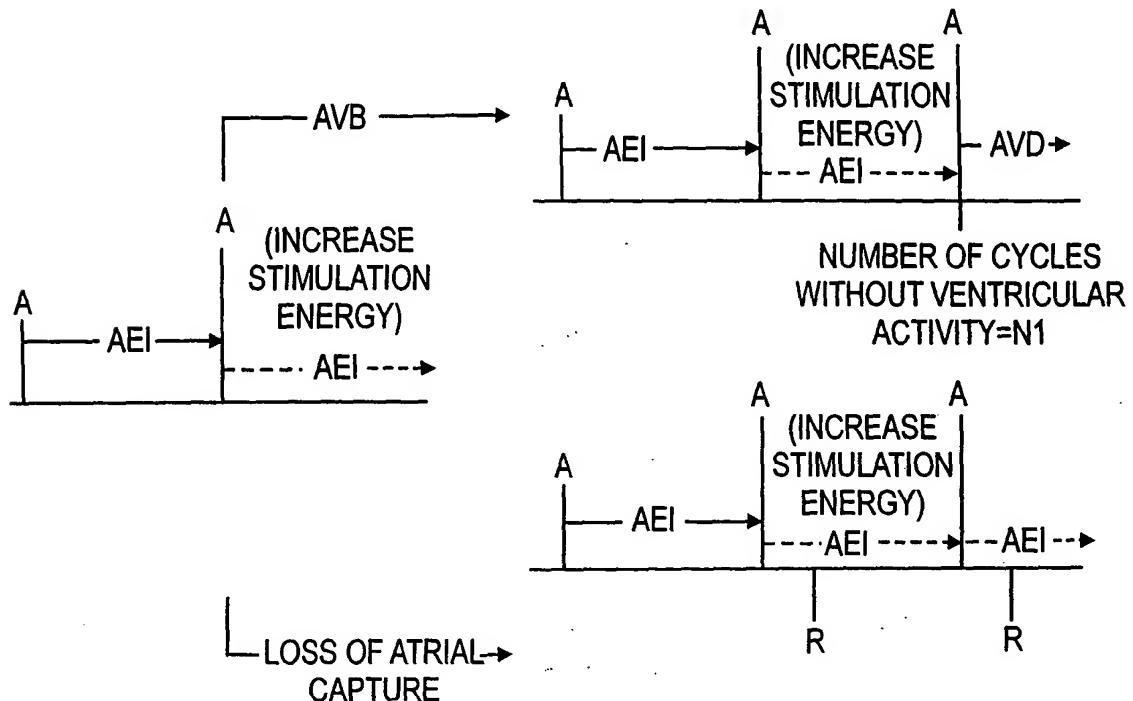

FIG. 2

SECOND CASE: MANAGEMENT OF LOSS OF ATRIAL CAPTURE OR OF AVB



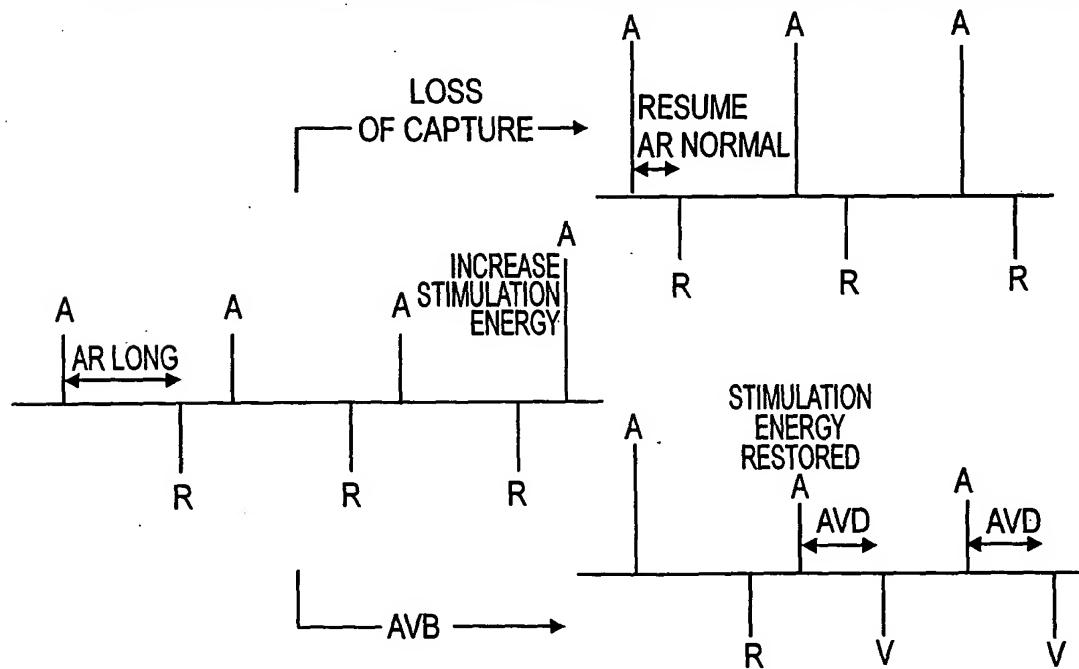

2/3

FIG. 3

THIRD CASE: MANAGEMENT OF LOSS OF ATRIAL CAPTURE OR OF AVB

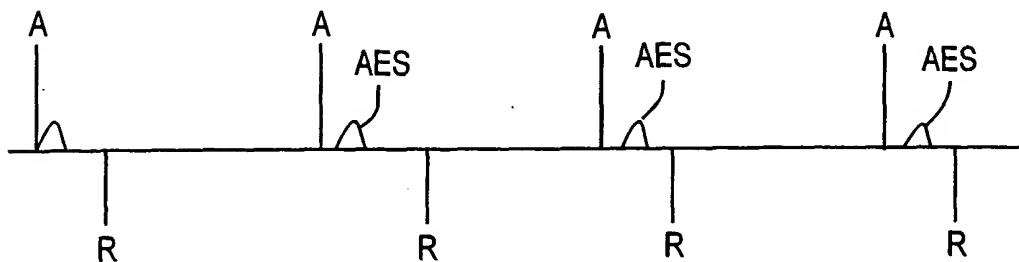

FIG. 4

FIRST CASE: SUSPICION OF LOSS OF ATRIAL DETECTION
(VENTRICLE NOT PRECEDED BY ATRIAL AND NO RR ACCELERATION)

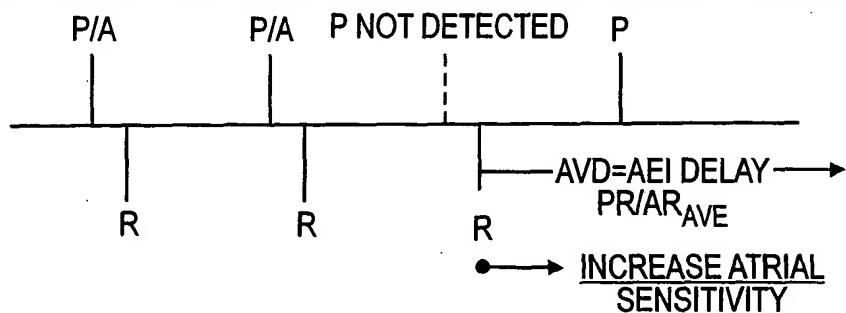

FIG. 5

SECOND CASE: SUSPICION OF LOSS OF ATRIAL DETECTION
(REDUCTION OF AR DELAY)



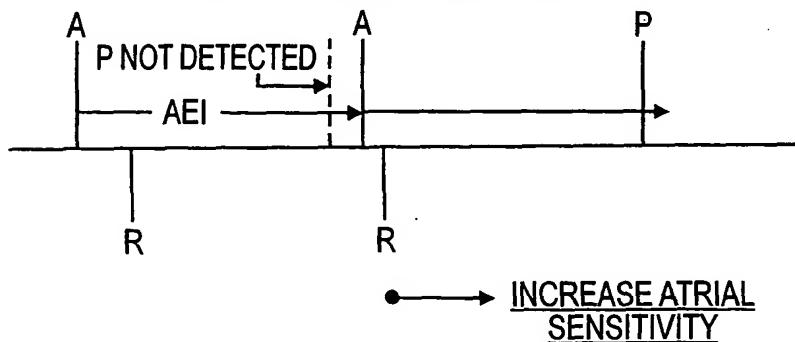

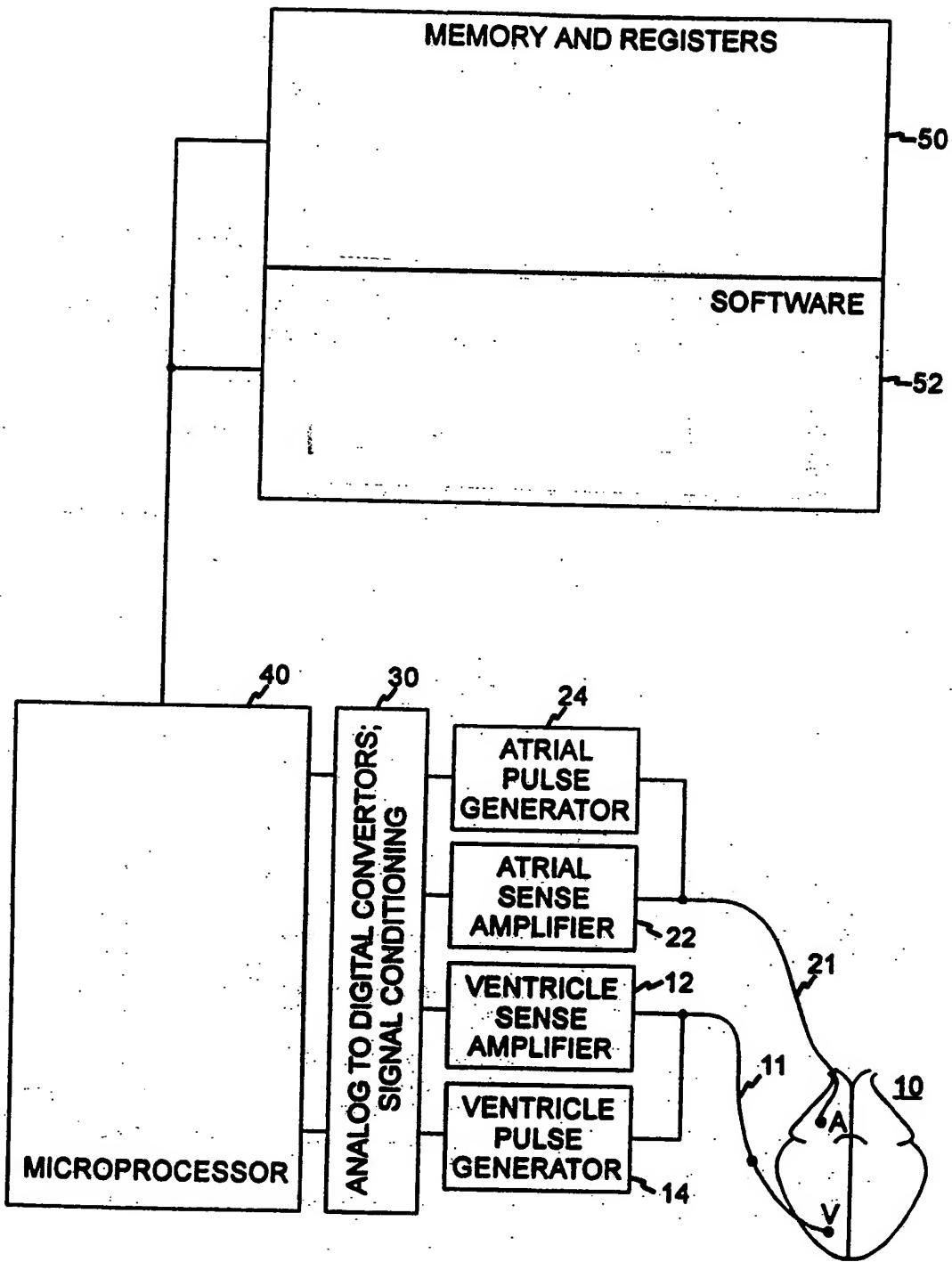

FIG. 6